症例 1 (40歳代)



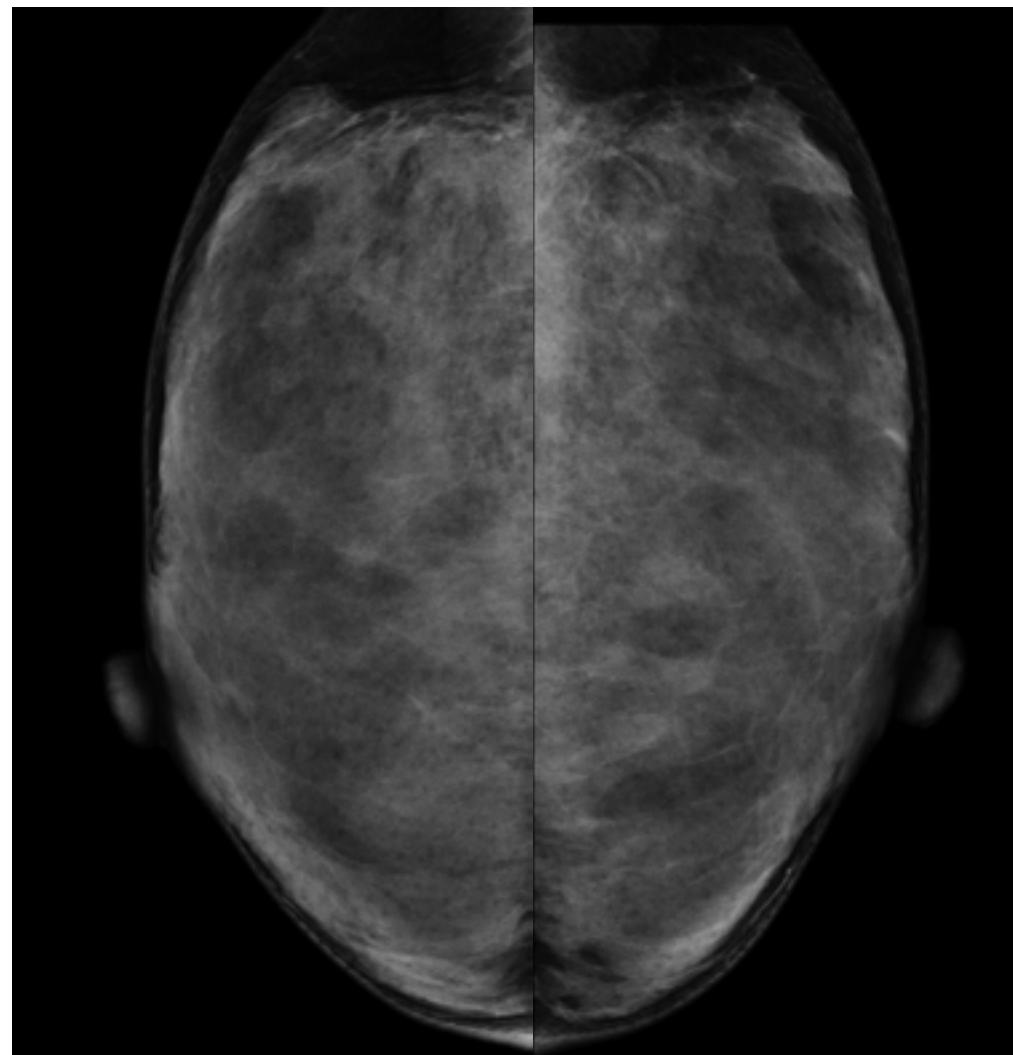

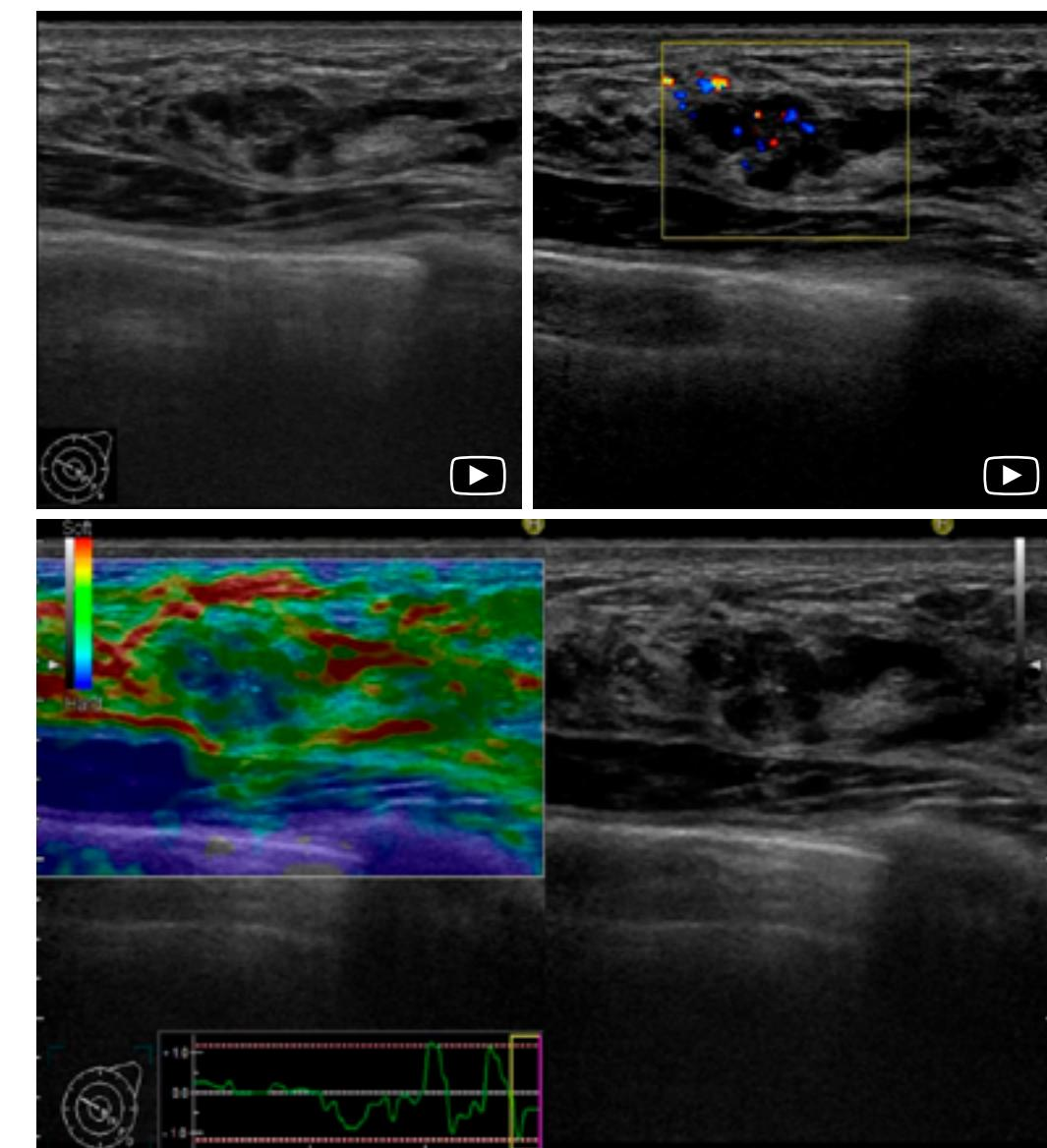

症例 2 (40歳代)



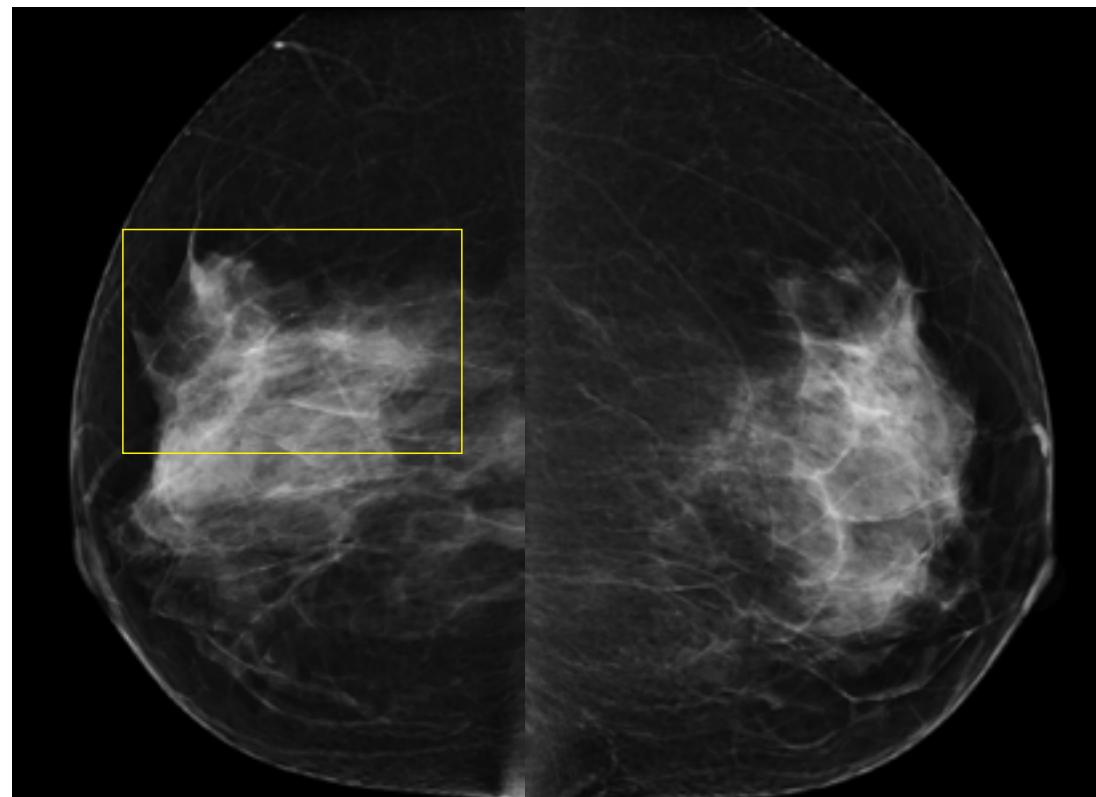

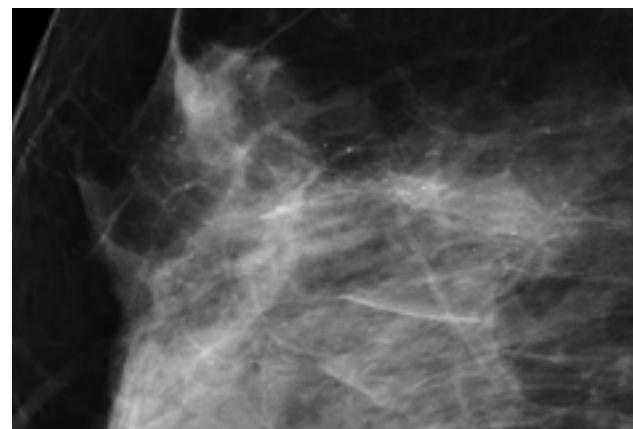

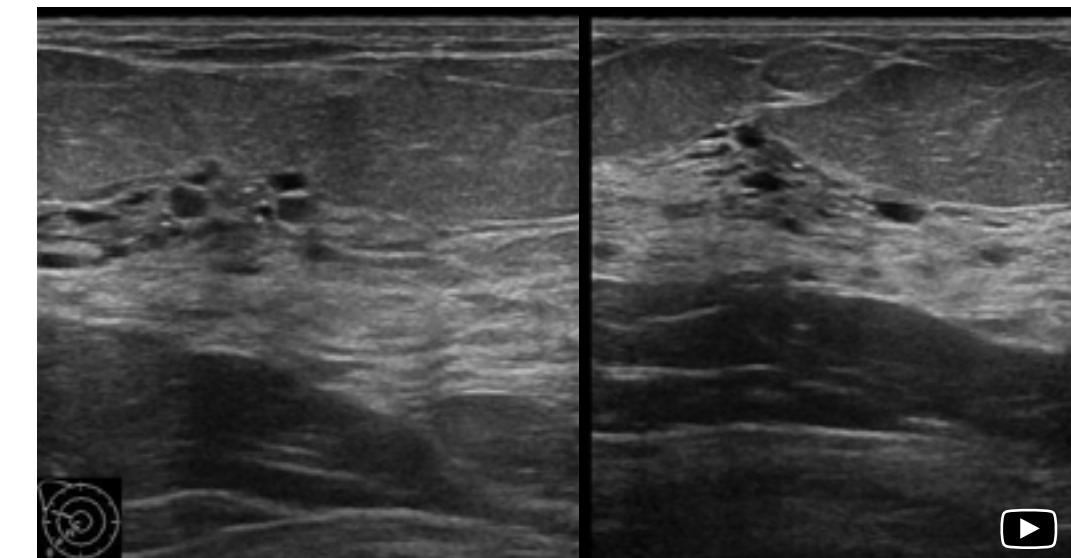

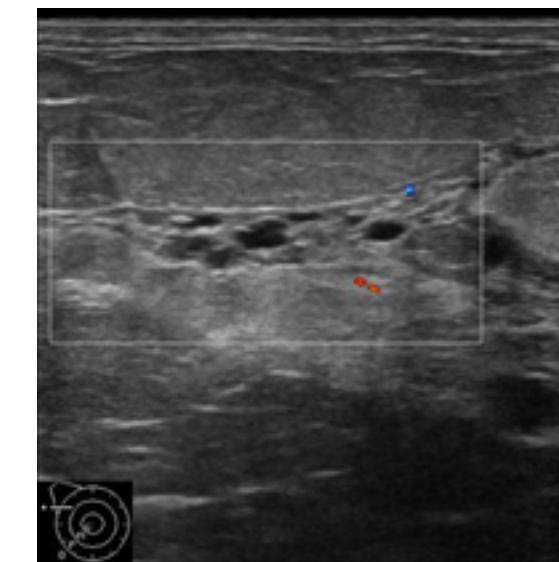

症例 3 (40歳代)



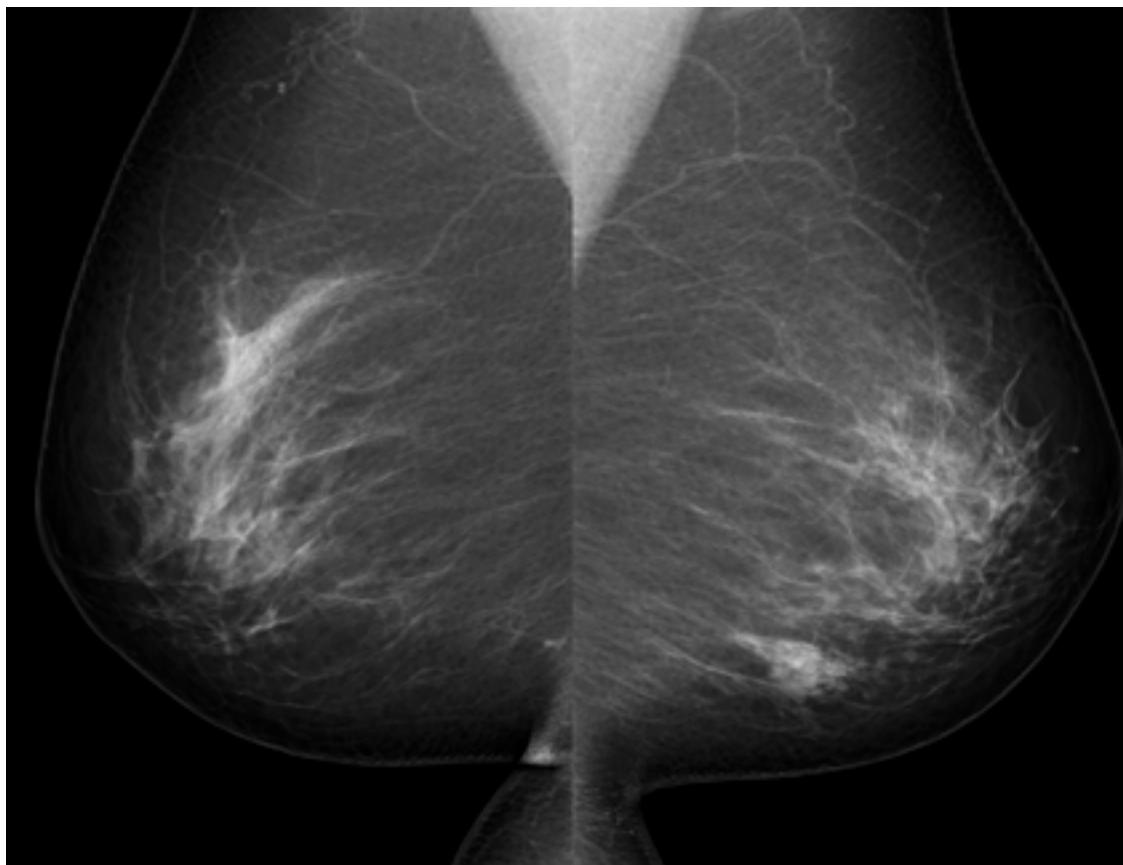

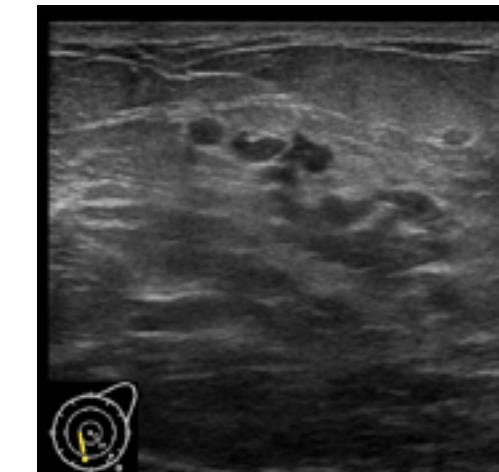

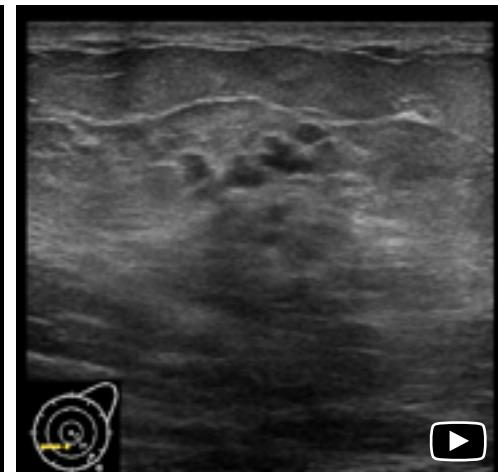

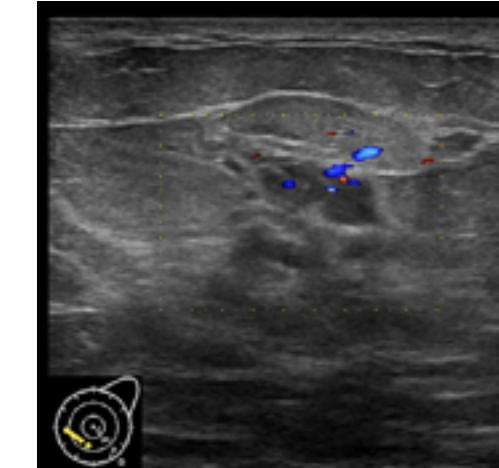

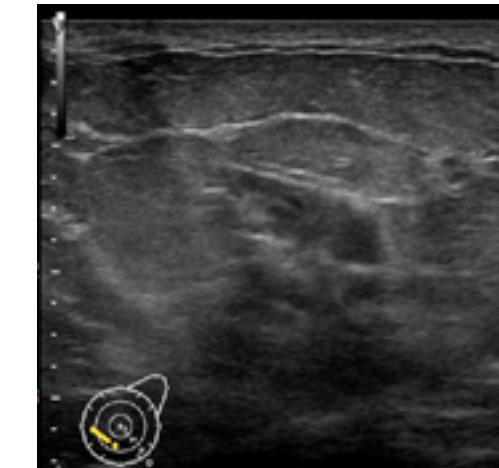

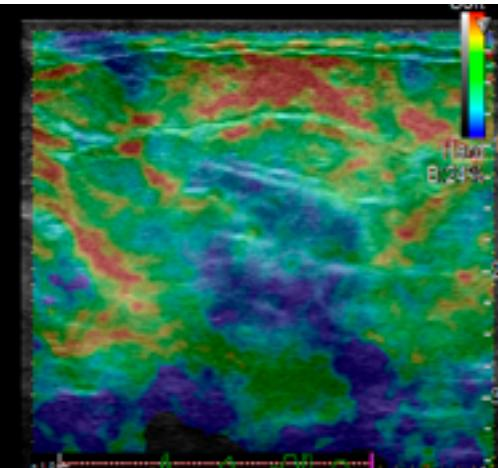

症例 4 (70歳代)



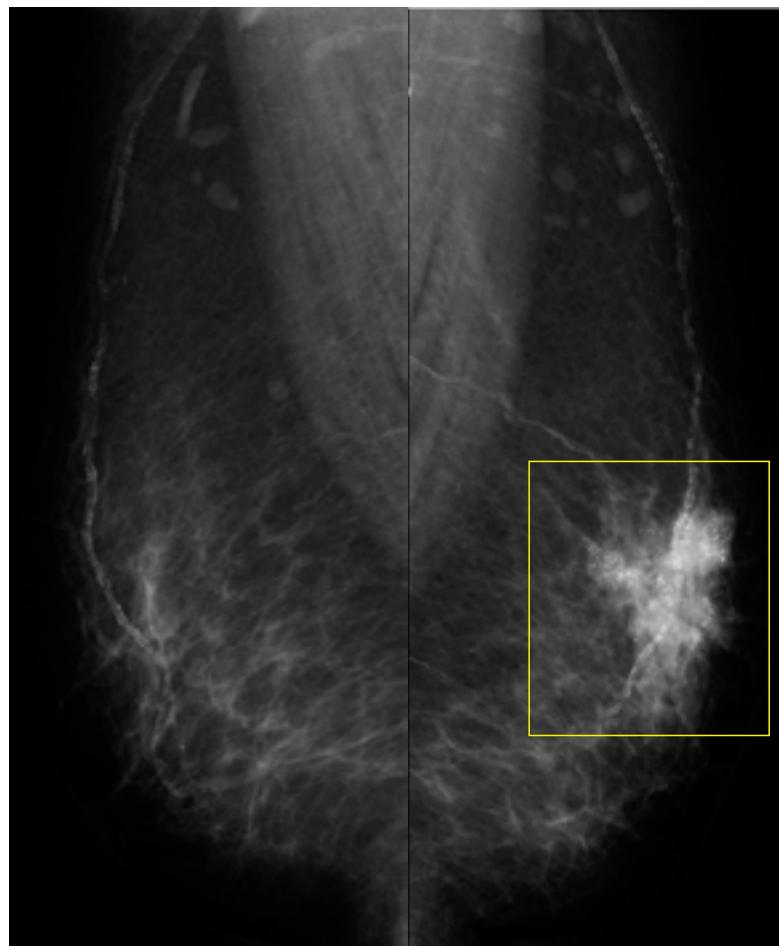

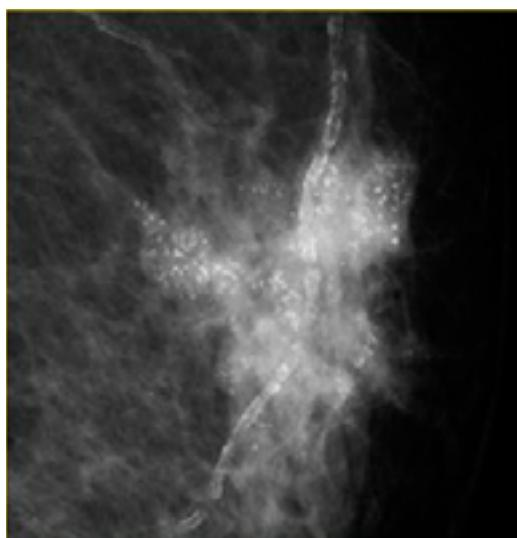

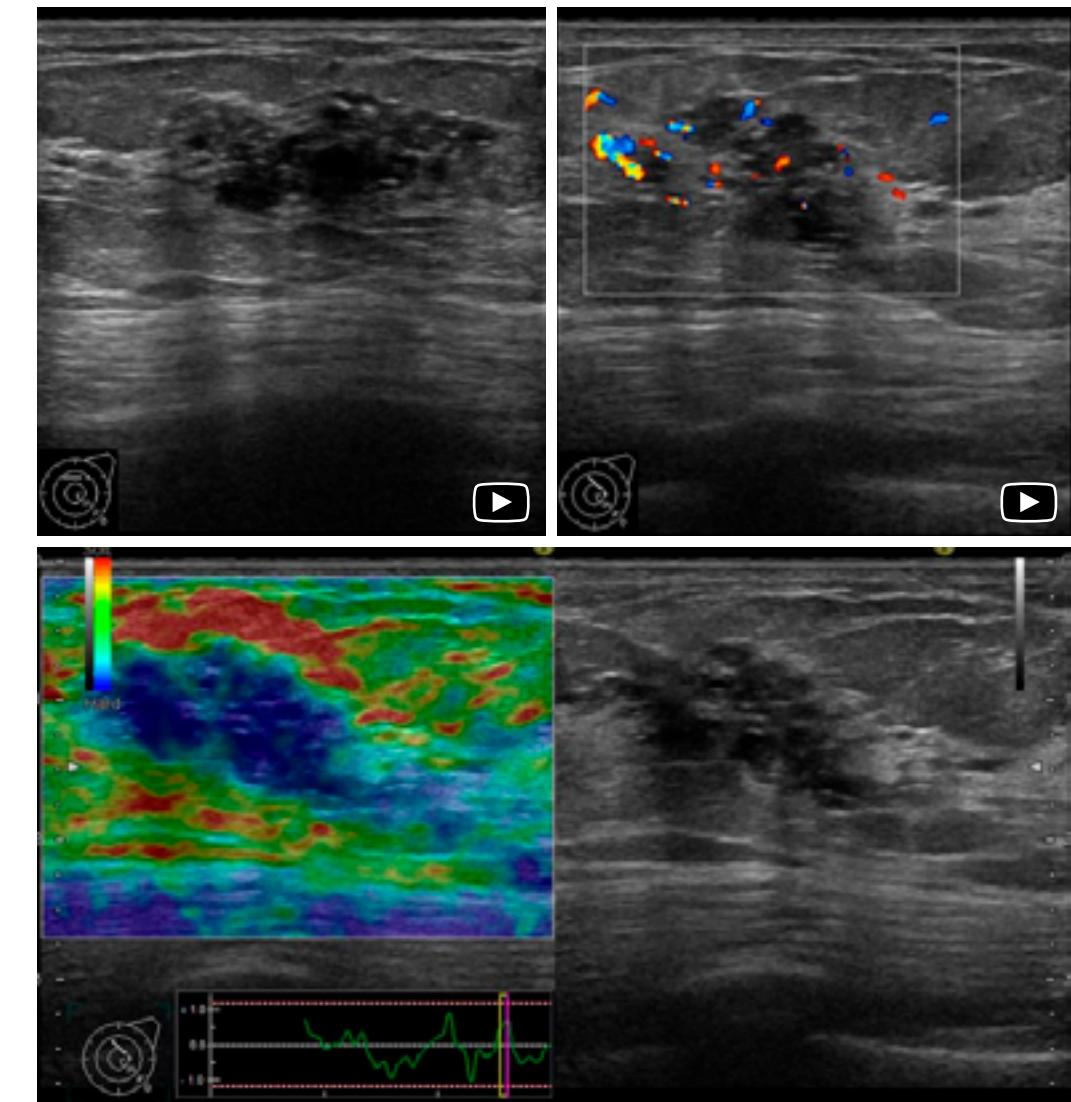

症例 5 (40歳代)



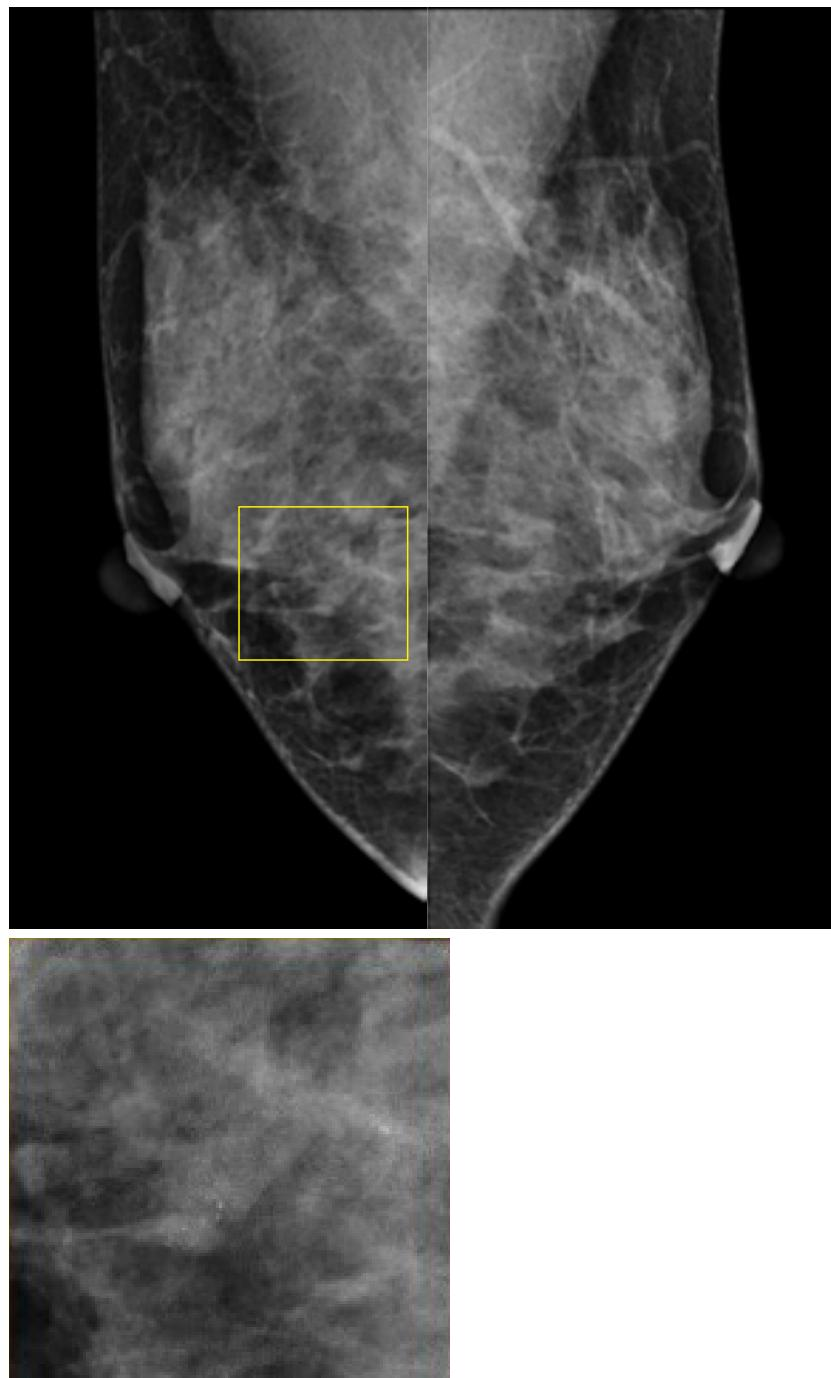

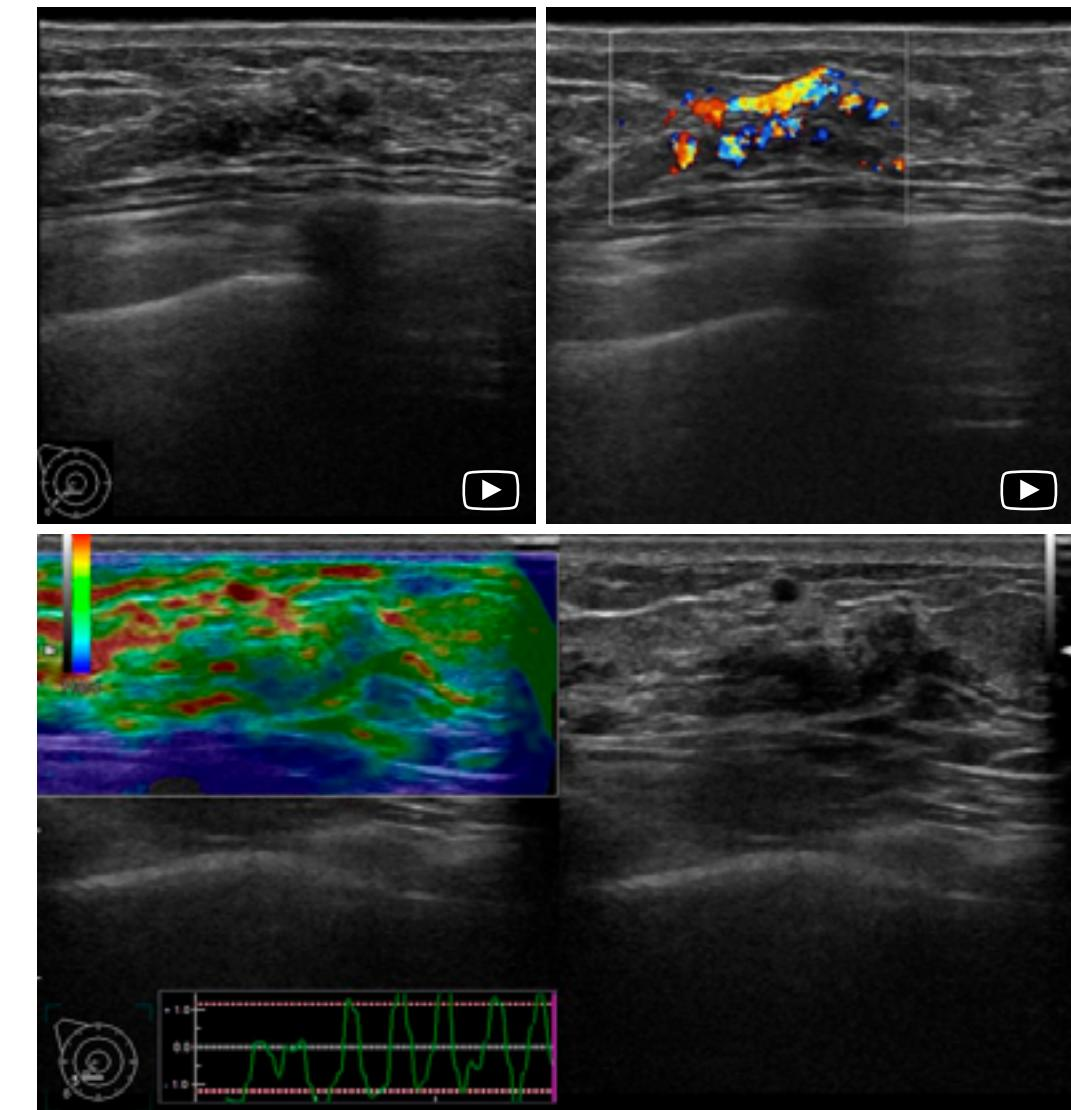

症例 6 (50歳代)



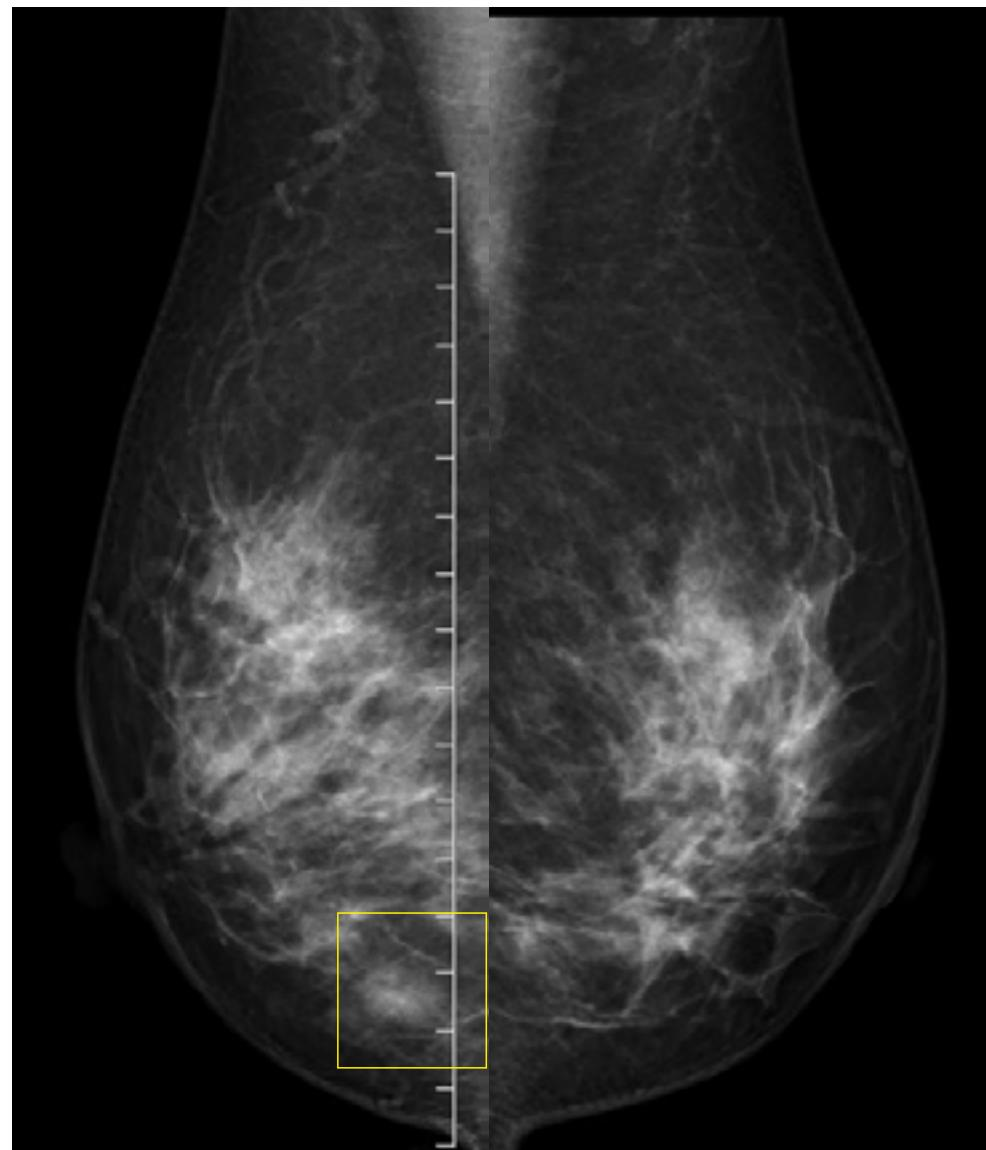

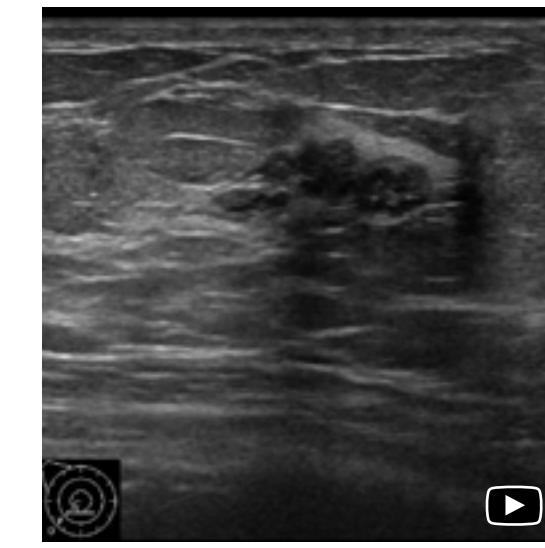

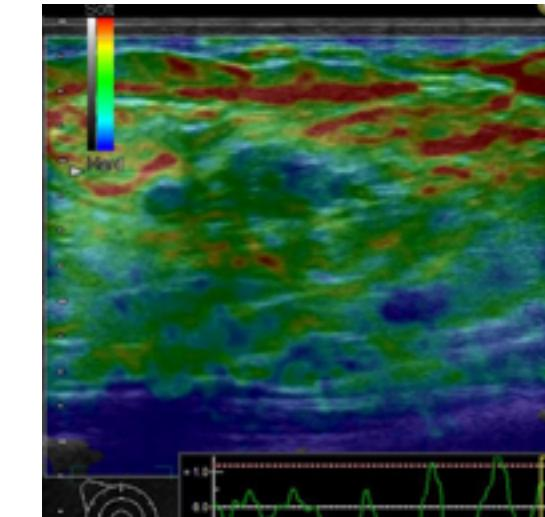

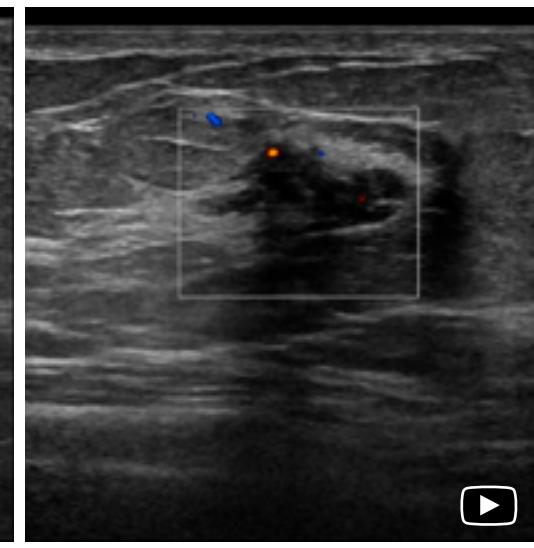

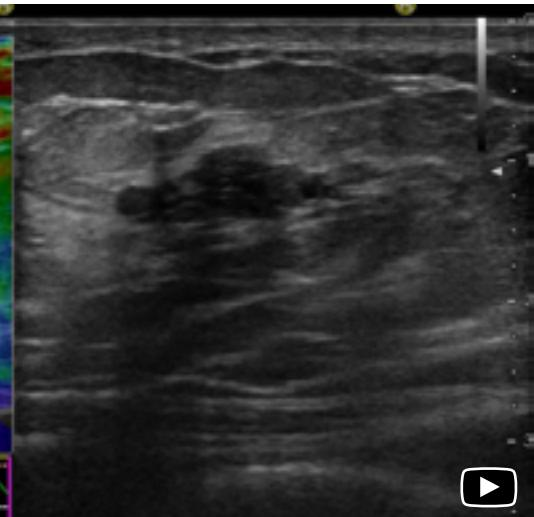

症例 7 (40歳代)



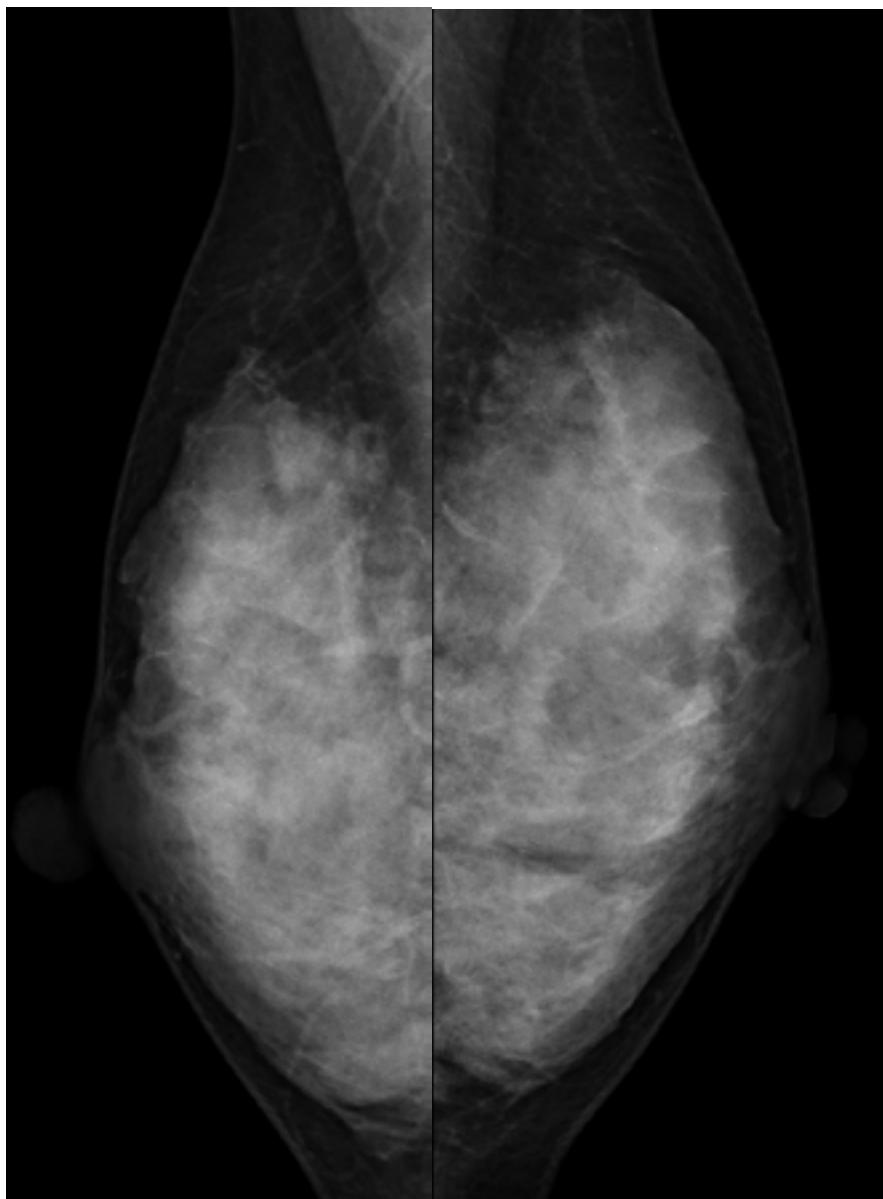

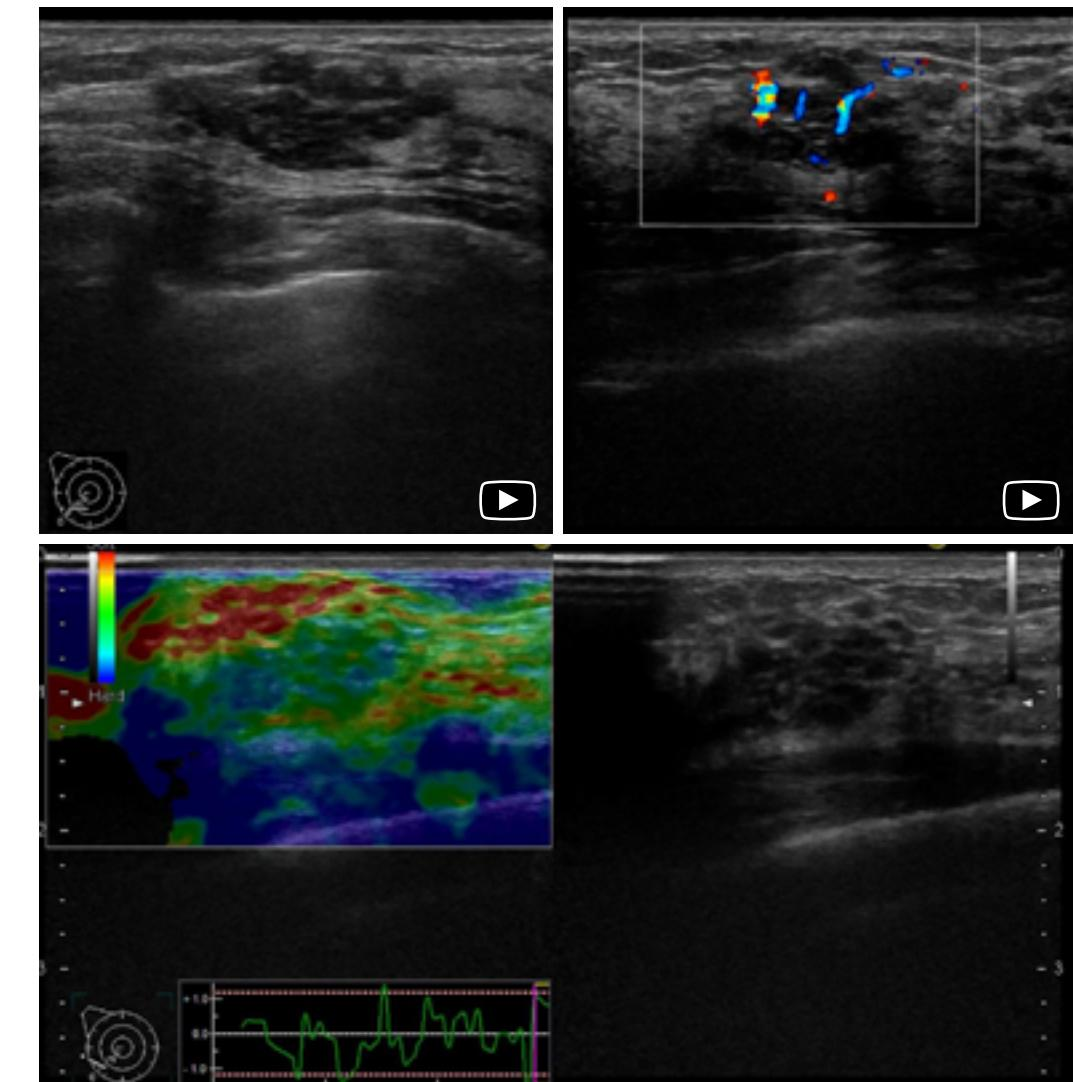

症例 8 (50歳代)



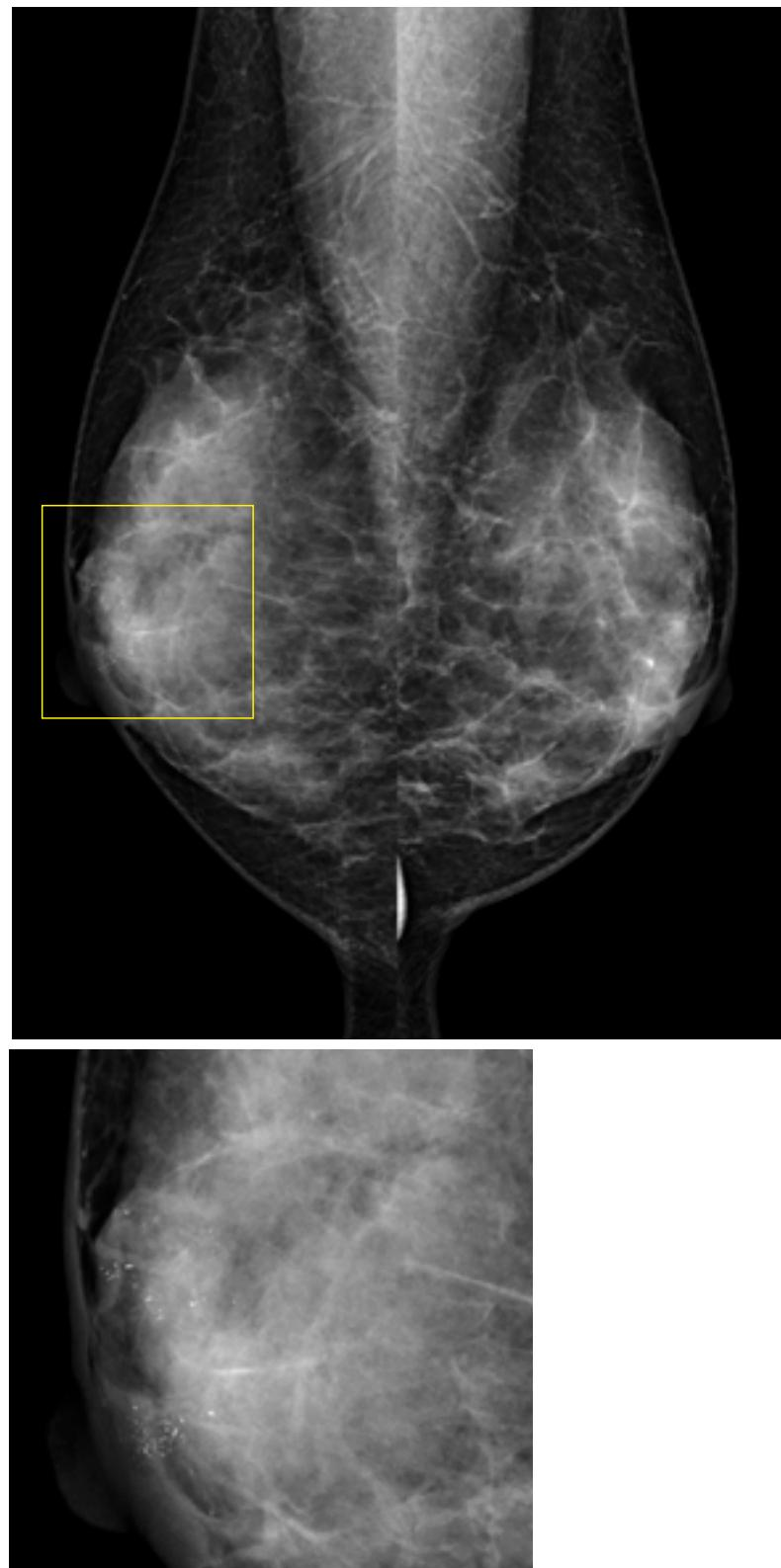

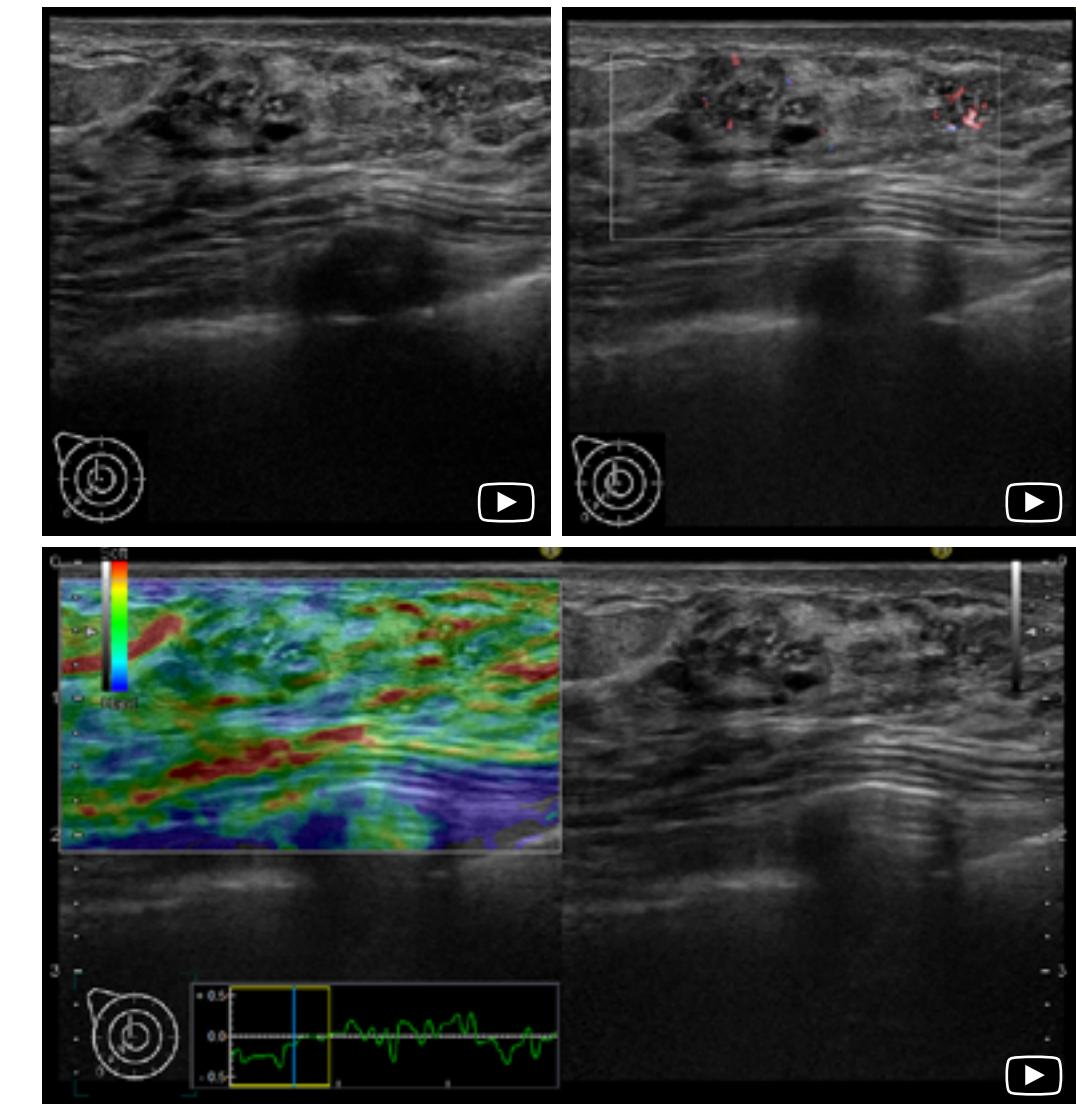

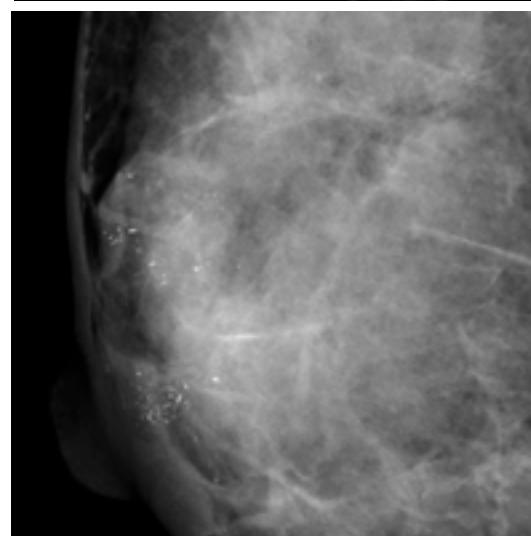

症例 9 (60歳代)



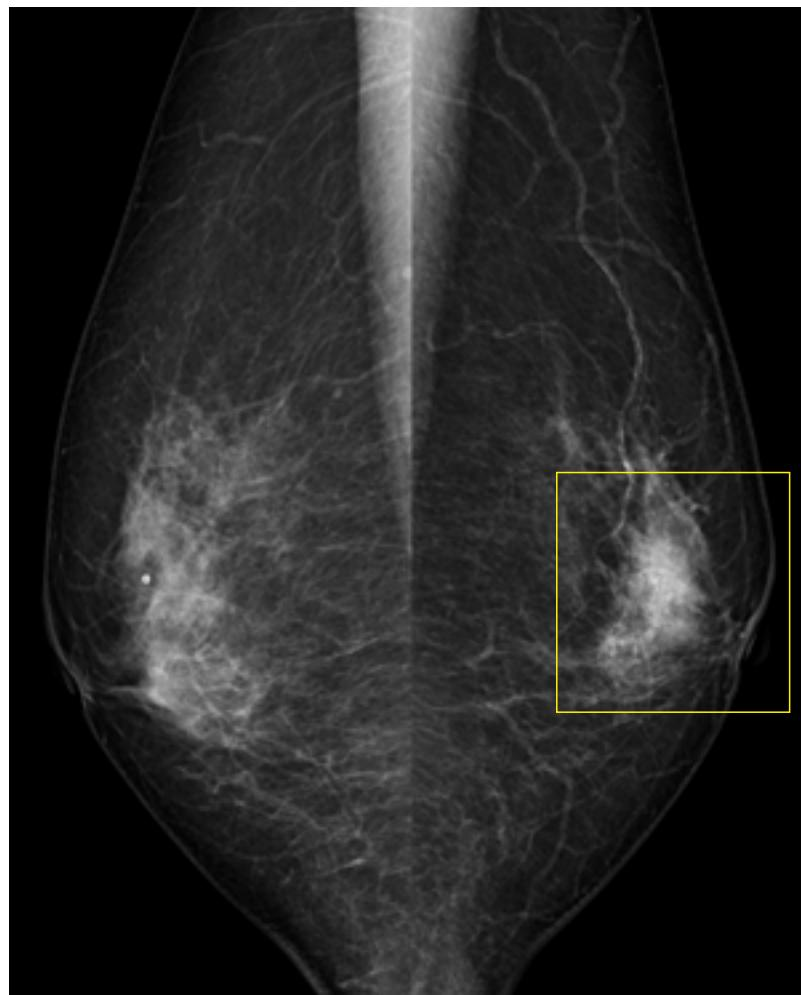

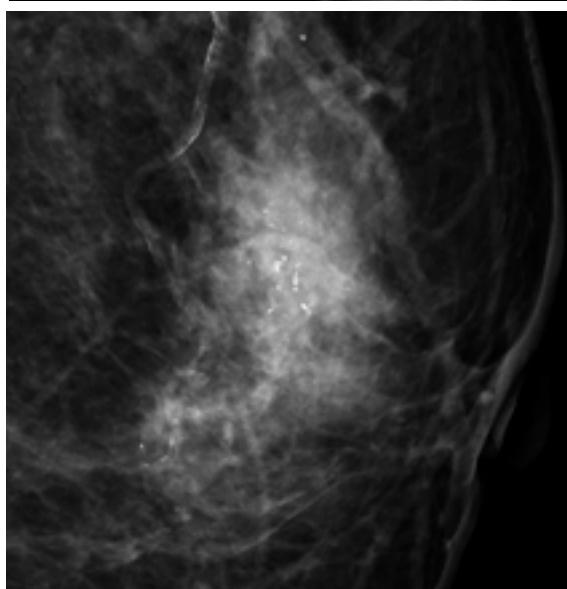

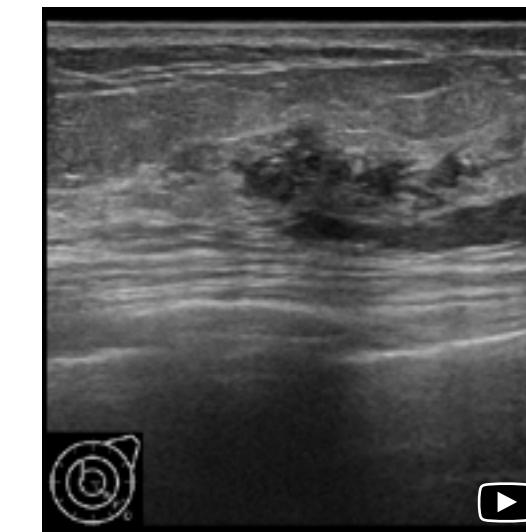

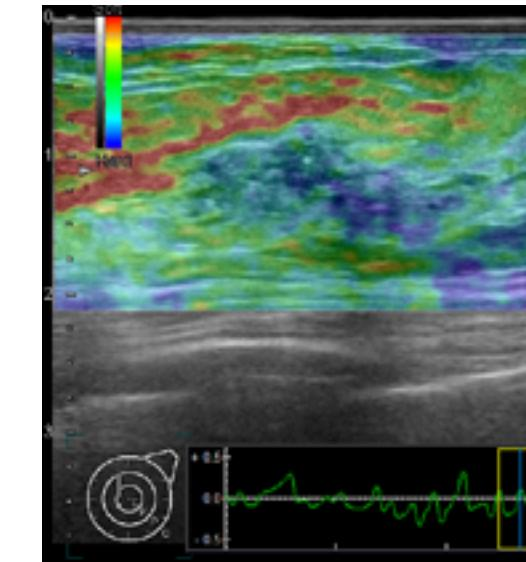

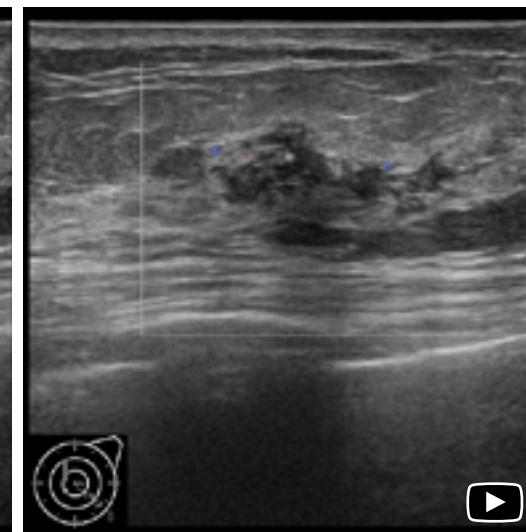

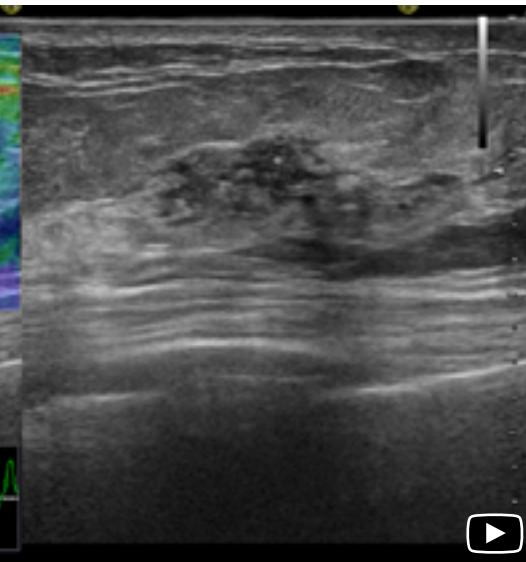

症例 10 (40歳代)

